MRI Findings in Patients with TMJ Click

Mahrokh Imanimoghaddam¹, Azam Sadat Madani², Elahe Mahmoudi Hashemi³

¹ Oral and Maxillofacial Diseases Research Center, Department of Oral and Maxillofacial Radiology, Faculty of Dentistry, Mashhad University of Medical Sciences, Mashhad, Iran ² Department of Prosthodontics, Faculty of Dentistry and Dental Research Center, Mashhad

University of Medical Sciences, Mashhad, Iran

³ Department of Oral and Maxillofacial Radiology, Faculty of Dentistry, North Khorasan University of Medical Sciences, Bojnurd, Iran

Received 2 September 2013 and Accepted 8 December 2013

Abstract

Introduction: It has been shown that joint click, an initial and common finding in internal derangement (ID), respond to neither conservative treatment nor surgical intervention. This raises the question as to whether it must be treated in the absence of other pertinent signs and symptoms, so the aim of this study was to investigate and compare the MRI findings of TMJ in both normal subjects and patients with click, in order to determine the importance of click in predicting TMJ pathological changes. Methods: A total of 26 patients with clinical symptoms of disk displacement with reduction (DDwR) according to RDC/TMD were compared to 14 normal subjects in terms of their MRI findings, including disk displacement, effusion, condylar osteoarthritic changes and disk deformities. Results: Out of 80 joints in total (52 affected joints in 26 patients and 28 joints in control group), 48 were shown with normal disk position in MRI whereas 28 (35%) and 4 (5%) were categorised as DDwR and (disk displacement without reduction) DDwoR, respectively. Statistically significant correlations were established between the following pairs of variables in order: Click and disk displacement, effusion and disk displacement, disk displacement and effusion with disk deformity. Conclusion: The correlation between the presence of click and disk displacement, disk deformity and effusion emphasizes the importance of MRI for an accurate diagnosis and development of an appropriate treatment plan in these cases and shows that clinical examination is not sufficient for these purposes.

Key words: Disk displacement, MRI, temporomandibular joint.

Imanimoghaddam M, Madani AS, Mahmoudi Hashemi E. MRI Findings in Patients with TMJ Click. J Dent Mater Tech 2014; 3(1): 28-36.

Introduction

Temporomandibular Disorders (TMDs) comprise major causes of non-dental pain in the orofacial region. They tend to affect mastication muscles and/or temporomandibular joint (TMJ) (1). TMDs often present with characteristic clinical findings, namely muscle tenderness to palpation, joint pain at rest or during motion, joint clicks and restricted joint motion (2).Anterior disk displacement is one of the major findings in TMJ internal derangement (ID), with DDwR and DDwoR as the most common types (3).The causes of temporomandibular dysfunction are generally complex in origin, with several theories proposed to explain the onset (4).

The primary objective in treating TMJ ID is to reduce pain and discomfort (5). Nevertheless, therapy, either conservative or surgical, has not been shown effective in alleviating click as the most common symptom (3). Chronic anterior disk displacement can cause the elongation of disk ligament as well as inferior retrodiscal lamina. It can also lead to the thinning of the posterior border of the disk. Click is primarily generated as the condyle moves over the displaced disk with morphologic changes (6). Controversy still remains as to whether or not anterior disk displacement (ADD) in the absence of other signs and symptoms such as pain and/or mouth opening limitation should be treated (1). Some believe it can be regarded as a normal variant, resulting from functional adaptation of the joints and/or aging. Others; however, tend to attribute Degenerative Joint Disease (DJD) to ADD (7). A non-invasive diagnostic tool, MRI provides accurate data with regard to disk position, effusion and bone changes. MRI shows disk position and morphology with high soft tissue resolution without exposing the patient to radiation (8). It is thus acknowledged as the gold standard means for TMJ evaluation so the aim of our study was to ascertain MRI findings in patients with click to determine the necessity of treatment.

Material and Methods

Study Sample and Design

In this cross-sectional study, we selected our subjects among patients with clinical signs and symptoms of disk displacement with reduction according to RDC/TMD criteria with no age limitation. The research diagnostic criteria for temporomandibular disorders (RDC/TMD) constitute a well-established diagnostic system that has been shown to be reliable for the diagnosis and assessment of TMD. It is the most widely used TMD diagnostic system in clinical research and allows multicenter and cross-cultural comparison of clinical findings. The RDC/TMD procedure includes assessment of the presence or absence of pain and joint sounds, intraoral and extraoral palpation of the masticatory muscles, and measurement of mandibular movement (Axis I). It also requires the collection of information on the patient's general health, pain characteristics, and psychosocial dysfunction (Axis II). Clinical examination of axis I divided into three parts (9) (Table 1). These patients were referred to TMD clinic, Department of Prosthodontics of Mashhad Faculty of Dentistry between March 2010 and October 2011.

Our exclusion criteria regarded those with an underlying systemic disease with joints involvement such as rheumatoid arthritis. Clinical examination and patient selection has been done with a professor of Prosthodontics of Mashhad Faculty of Dentistry.

Among patients referred to Department of Prosthodontics with no TMD signs) including pain, joint sounds, masticatory muscle tenderness and limitation in jaw movements) according to RDC/TMD, those who consented to our investigation terms were selected as control subjects. The study was approved by the Ethics and Investigation Review Board of the Dental Science University of Mashhad. With no extra charge, MRI was taken for our selected group of patients and control subjects following their consent.

Magnetic Resonance Imaging

MRI was carried out with a 1.5 tesla (Magnetumavento Siemens Supper conductive 32 channels, Siemens AG, Muenchen, Germany) with a bilateral (6-cm) surface coil for the right and left TMJ study. Oblique sagittal images perpendicular to the long axis of the condyles were acquired for each joint.

Proton Density (PD) images (TR=3400ms, TE=42ms, FOV=14cm, slice thickness=3mm, matrix size 512*512) and T2-weighted (TR=3000ms, TE=73ms, FOV=14cm, slice thickness=3mm, matrix size 512*512) images were taken in subjects at both closed mouth and maximum opening mouth positions. For the open mouth position, a combination of disposable tongue depressors was placed between the upper and lower teeth to stabilize the mandible and achieve maximal opening range. Image analysis has been done with a professor of oral and maxillofacial radiology in Mashhad Faculty of Dentistry.

Image Analysis (Table 2)

Table 1. RDC/TMD classification							
Diagnosis	Description	Comments/source					
Ia	Myofascial pain	RDC/TMD Ia					
Ib	Myofascial pain with limited opening	RDC/TMD Ib					
IIa	Disc displacement with reduction	RDC/TMD IIa					
IIb	Disc displacement without reduction with limited opening	RDC/TMD IIb					
IIc	Disc displacement without reduction, without limited opening	RDC/TMD IIc					
IIIa	Arthralgia	RDC/TMD IIIa					
IIIb	Osteoarthritis of the TMJ	RDC/TMD IIIb					
IIIc	Osteoarthrosis of the TMJ	RDC/TMD IIIc					

rable 2. Normal and pathologic findings of TMJ components in MRI						
	normal	Abnormal				
Disk	Thick posterior border of the disk lying over	DDwR: A posterior border of the disk is				
position	the condyle and central thin zone against the	anterior to the condyle in close mouth but				
	anterior prominence in close mouth and thin	displaced to normal relationship in open mouth				
	intermediate zone between the condyle and	DDwoR: The posterior border was located				
	the articular eminence in open mouth	anteriorly to the condylar head either at closed				
		or open mouth				
Effusion	no area or thin lines of hyperintensity	The presence of areas of high signal intensity				
		greater than 2mm of superior inferior height or				
		anterior posterior length inside the articular				
		space				
Condyle	The cortex of the condyle are intact and the	osteoarthritis is characterized radiographically				
	shape of condyle is normal .the cortex have	by flattening and irregularities of the articular				
	low signal intensity but the articular covering	surfaces, osteophytosis and erosion				
	of the joint have a higher signal intensity.					
Disk shape	In sagittal plane disk is biconcave with a	Disk deformity including thick posterior band,				
-	bowtie appearance	biconvex, elongated, folded				

Table 2. Normal and pathologic findings of TMJ components in MRI

Disk Position

Normal: The posterior border of the articular disk was located above the apex of the condylar head (at 12 o'clock position) in the intercuspal position and thin intermediate zone between the condyle and the eminence in maximum open mouth position (10) (Fig. 1).

Disk displacement with reduction (DDwR): The posterior border of the articular disk was located anteriorly to the condylar head at the closed mouth position but normal disk condyle relationship established in maximal opening position (10) (Fig. 1).

Disk displacement without reduction (DDwoR): The posterior border was located anteriorly to the condylar head either at closed or maximal opening positions (10) (Fig.1).

<u>Effusion</u>

No effusion: No area or thin lines of hyperintensity (11).

Effusion: The presence of areas of high signal intensity greater than 2mm of superior inferior height, or anterior posterior length inside the articular space (11) (Fig.2).

Osteoarthitic Changes of the Condyle

The diagnosis of osteoartritic changes was made when one or more of the following signs were present on the condyle: flattening, osteophytes, erosions and sclerosis (12) (Fig. 3).

Disc Deformity

Disc morphology was described as biconcave (normal shape), lengthened, biconvex, thick posterior border, and others (defined as folded and rounded) (13) (Fig.4).

Statistical Analysis

Fisher exact test and independent t-test were applied for data analysis. Statistical significant level was set as 0.05. Data was analyzed, using SPSS (Statistical Package for the Social Sciences, version 11.01; SPSS, Chicago, IL).

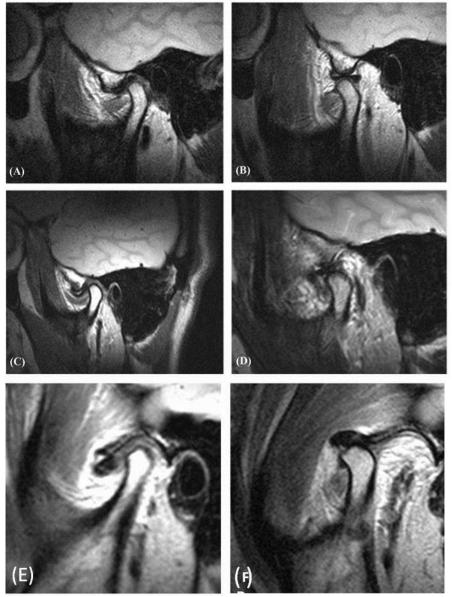

Figure 1. Normal TMJ disk position in closed (A) and open (B) mouth positions in PD images in the right TMJ of a normal patient. Anterior disk displacement in closed (C) mouth position in a patient with DDwR. Anterior disk displacement in closed mouth(C) and normal disk position in open mouth (D) observed in a patient with DDwR. Anterior disk displacement in closed (E) mouth position in a patient with DDwoR which did not return to its normal position in mouth opening (F) in PD images

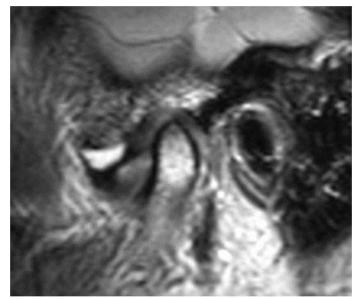

Figure 2. Effusion in anterior recess of superior articular space in a patient with unilateral click in T2 weighted image

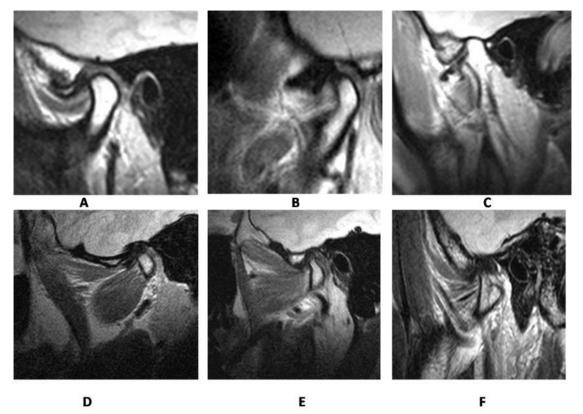

Figure 3. Condylar osteoarthritic deformities in patients in PD images: A) Normal condyle and anterior disk displacement. B) osteophyt. C) Severe condylar erosion and disk deformity. D) Condylar flattening in superior surface.E) Condylar flattening in posterior surface. F) Bifid condyle in a normal patient

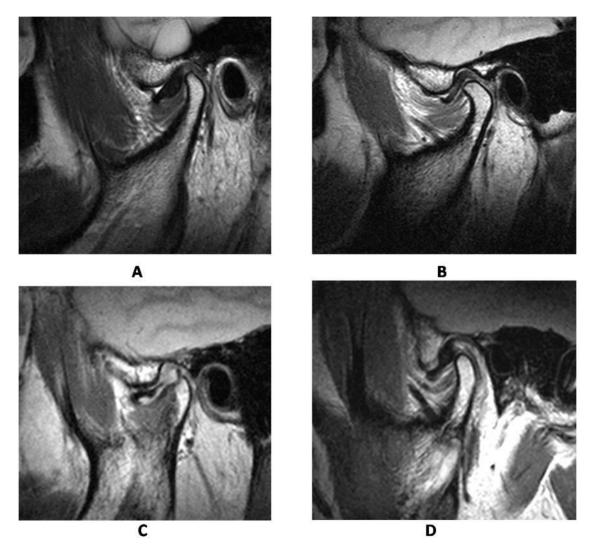

Figure 4. Disk deformities in patients in PD images: A) Biconcave, B) Elongated, C) Folded, D) Posterior thick band

Results

In this study, 26 patients (20 women, 6 men) with unilateral or bilateral TMJ click (study group) and 14 subjects (10 women and 4 men) (control group) were evaluated.

The mean age and standard deviation in study and control group were 26.5; 6.4 and 28.4; 7.5 respectively. The two groups were not shown to be significantly different from each other in terms of gender distribution and age (P=0.718 and P=0.400). Bilateral and unilateral click could be found in 16 and 10 patients in order.

Out of 80 joints (52 in study group and 28 in control group), 48 (60%) were normal concerning disk position while DDwR prevalence was shown to be 35% (28), as opposed to a mere 4 (5%) for DDwoR. There was no significant statistical difference regarding disk displacement between the two groups (P=0.131) (Table 3) but, a statistically significant relationship was found between the presence of click in clinical exam and disk

displacement on MRI (P=0.043). A tremendous 71.4% of cases with DDwR on MRI had click in their physical exam whereas only 41.7% of normal subjects were reported with this sign (Table 4). There was a significant correlation between effusion and disk position on MRI (P=0.006) (Table 5). Osteoartritic changes were found in 52.5% of cases, with flattening (25%) and erosion (21.3%) as the most common types. There wasn't significant relationship between these changes and disk position (table 5).Disk deformity had a significant relationship with disk displacement (P=0.00) in which normal disk shape had a higher prevalence (68.8%) in normal joints while disk deformity was more common in joins with disk displacement in MRI. We also managed to establish a significant correlation between disk deformity and effusion (P=0.029) in which 88.9% joints with effusion showed disk deformity while in normal joints it was 54.9%.

Disk Position	Patient group		0 1	ol group	Total		
	No.	%	No.	%	No.	%	
Normal	27	51.9	21	75.0	48	60	
DDwR	22	42.3	6	21.4	28	35	
DDwoR	3	5.8	1	3.6	4	5	
Total	52	100	28	100	80	100	

Table 3. Disk position in patient and control group in MR sagittal images

Exact chi square test: P value=0.131 Pearson chi square=4.058

Table 4. The correlation between TMJ click and disk position in sagittal images

	cl	click		click	Total	
Disk Position	No.	%	No.	%	No.	%
Normal	20	41.7	28	58.3	48	100
DDwR	20	71.4	8	28.6	28	100
DDwoR	2	50	2	50.0	4	100
Total	42	52.5	38	47.5	80	100

Exact chi square test: P value=0.043 Pearson chi square=6.292

Table 5. Relationship between disk position and effusion, condylar osteoarthritic changes and disk deformity

Disk position	Normal 48(60%)		DDwR 28(35%)		DDwoR 4(5%)		Total 80		P(2-side)
Ĩ									
	N	%	N	%	Ν	%	Ν	%	
Effusion	1	2.08	7	25.0	1	25.0	9	11.2	0.006^{a}
No effusion	47	97.9	21	75.0	3	75.0	71	88.8	
Osteoarthritic changes	22	48.5	16	57.1	4	100.0	42	52.6	0.095^{b}
No Osteoarthritic changes	26	54.2	12	42.9	0	0.0	38	47.5	
Disk deformity	15	31.3	21	75.0	4	100.0	40	50.0	0.00°
No disk deformity	33	68.8	7	25.0	0	0.0	40	50.0	
						-			

a) Exact chi square test P value=0.006 Pearson chi square=10.099

b) Exact chi square test P value=0.095 Pearson chi square=4.717

c) Exact chi square test P value=0.000 Pearson chi square=17.750

Discussion

In this study, 26 patients with clinical signs and symptoms of disk displacement with reduction according to RDC/TMD criteria and 14 patients in control group were examined. Women comprised 76.9% of the patients, which was in agreement with a higher prevalence of TMD in this gender (14,15). Mid age in patient group and control group was 26.5 and 28.4 respectively. Katzberg et al. (16) also reported similar findings (29.2% and 27.3%) with a higher propensity for young adults.

Normal disk position were reported in 51.9% of cases whereas disk displacement with or without reduction was found in 42.3% and a mere 5.8% of

patients respectively. El-Essawy et al. (17) had reported an approximately similar percentage of normal disk position but slightly higher in DDwR group (45%), possibly owing to different inclusion criteria in their study design.In Dias et al study 58.42% joints with signs and symptoms of temporomandibular disorder had disk displacement in MRI among which anterior displacement of the disk with reduction was the most common, occurring in 67.18% cases (18).As to our control group, normal disk position was found in 75% of cases, slightly less than what El-Essawy reported (80%) (DDwR and DDwoR prevalence were 21.4% and 3.6% in order). Surprisingly, a large proportion of those with a clinical click were revealed to have a normal disk position on MRI (80.76% of the total had a clinical click of which 51.9% had normal disk position radiographically). This can be accounted for the pitfalls in the clinical exam as to the inevitably confusing similarity between symptomatic hypermobility and reciprocal click in patients with DDwR (19).

Yang et al. (12) reported higher rates for effusion (57.7%), compared to only 11.3% in our study as they only examined joints with DDwoR. We found effusion in 21% of joints with normal disk position, 25% with DDwR and DDwoR. The former correlation was statistically significant, in agreement with Manfredini et al. (10).

Disk morphology was normal in 68.8% of joints. Thick posterior border was the most common deformity with DDwR, so was what Orhan et al. (13) reported. 4 joints (100%) with DDwoR showed folded shape, which was in agreement with Hirata et al. (19) study. Disk is one of the TMJ structures which are responsible for absorbing articular movement forces. When there is any inconsistency in TMJ movement, the first to be remodeled would be the articular disk. If the disk no longer took part in this movement, other structures would absorb this movement force resulting in greater remodeling (20).

Our findings were similar to Yang et al. (12) and Dias et al. (18) studies in terms of osteoartritic changes frequently: Yang et al. with 55.3% and Dias et al. with 53.94% whereas ours were 52.5%, the most common of which flattening. It is our assumption that it is a primary change in TMJ osteoarthritis. 48.5% joints without disk displacement showed osteoartritic changes, which this can be the result of physical adaptation to other conditions such as age, facial trauma and parafunctions (21).

Conclusion

TMD was shown to prevail more frequently among young adults and female population. A strong correlation exists between disk displacement on MRI and TMJ click. Nevertheless, confusing similar clinical signs such as hyper mobility should not be ignored as clinical click was also noted in those with normal MRI findings. Last but not least is that disk effusion also coincides with disk displacement and/or deformity.

Acknowledgment

We gratefully acknowledge the support of Vice Chancellor for Research of Mashhad University of Medical Sciences.

References

- Park JW, Song HH, Roh HS, Kim YK, Lee JY. Correlation between clinical diagnosis based on RDC/TMD and MRI findings of TMJ internal derangement. Int J Oral Maxillofac Surg 2012;41:103-8.
- Dworkin SF, LeResche L. Research diagnostic criteria for temporomandibular disorders: review, criteria, examinations and specifications, critique. J Craniomandib Disord 1992;6:301-55.
- Bakke M, Møller E, Werdelin LM, Dalager T, Kitai N, Kreiborg S. Treatment of severe temporomandibular joint clicking with botulinum toxin in the lateral pterygoid muscle in two cases of anterior disc displacement. Oral Surg Oral Med Oral Pathol Oral Radiol Endod 2005;100:693-700.
- Wanyura H, Wagner T, Samolczyk-Wanyura D. Borreliaburgdorferi-- a potentially aetiological factor in TMJ disorders? Preliminary report. J Craniomaxillofac Surg 2008;36:28-33.
- Roh HS, Kim W, Kim YK, Lee JY. Relationships between disk displacement, joint effusion, and degenerative changes of the TMJ in TMD patients based on MRI findings. J Craniomaxillofac Surg 2012;40:283-6.
- Jeffery P. Management of Temporomandibular Disorders and Occlusion. St. Louis: Mosby, 2003.
- Emshoff R, Rudisch A, Innerhofer K, Bösch R, Bertram S. Temporomandibular joint internal derangement type III: relationship to magnetic resonance imaging findings of internal derangement and osteoarthrosis. An intraindividual approach. Int J Oral Maxillofac Surg 2001;30:390-6.
- Kaya K, Dulgeroglu D, Unsal-Delialioglu S, et al. Diagnostic value of ultrasonography in the evaluation of the temporomandibular joint anterior disc displacement. J Craniomaxillofac Surg 2010;38:391-5.
- Wiese M, Svensson P, Bakke M, ListTh, Hintze H, Petersson A, Knutsson K, Wenzel A. Association between temporomandibular joint symptoms, signs, and clinical diagnosis using the RDC/TMD and

radiographic findings in temporomandibular joint tomograms. Journal of Orofacial Pain 2008;22:239-50.

- Manfredini D, Basso D, Arboretti R, Guarda-Nardini L. Association between magnetic resonance signs of temporomandibular joint effusion and disk displacement. Oral Surg Oral Med Oral Pathol Oral Radiol Endod 2009;107: 266-71.
- Manfredini D, Tognini F, Zampa V, Bosco M. Predictive value of clinical findings for temporomandibular joint effusion. Oral Surg Oral Med Oral Pathol Oral Radiol Endod 2003;96: 521-6.
- Yang X, Pernu H, Pyhtinen J, Tiilikainen PA, Oikarinen KS, Raustia AM. MR abnormalities of the lateral pterygoid muscle in patients with nonreducing disk displacement of the TMJ. Cranio 2002;20:209-21.
- 13. Orhan K, Nishiyama H, Tadashi S, Murakami S, Furukawa S. Comparison of altered signal intensity, position, and morphology of the TMJ disc in MRI images corrected for variations in surface oil sensitivity. Oral Surg Oral Med Oral Pathol Oral Radiol Endod 2006;101:515-22.
- 14. Taskaya-Yilmaz N, Ceylan G, Incesu L, Muglali M. A possible etiology of the internal derangement of the temporomandibular joint based on the MRI observations of the lateral pterygoid muscle. Surg Radiol Anat 2005;27:19-24.
- D'Ippolito SM, Borri Wolosker AM, D'Ippolito G, Herbert de Souza B, Fenyo-Pereira M. Evaluation of the lateral pterygoid muscle using magnetic

resonance imaging. Dentomaxillofac Radiol 2010;39:494-500.

- 16. Katzberg R, Tallents R. Normal and abnormal temporomandibular joint disc and posterior attachment as depicted by magnetic resonance imaging in symptomatic and asymptomatic subjects. J Oral Maxillofac Surg 2005;63:1155-61.
- El-Essawy MT, Al-Nakshabandi NA, Al-Boukai AA. Magnetic resonance imaging evaluation of temporomandibular joint derangement in symptomatic and asymptomatic patients. Saudi Med J 2008;29:1448-52.
- Dias IM, Coelho PR, Picorelli Assis NM, Pereira Leite FP, Devito KL. Evaluation of the correlation between disc displacements and degenerative bone changes of the temporomandibular joint by means of magnetic resonance images. Int J Oral Maxillofac Surg 2012;41:1051-57.
- Naeije M, Kalaykova S, Visscher CM, Lobbezoo F. Evaluation of the research diagnostic criteria for temporomandibular disorders for the recognition of an anteriordisc displacement with reduction. J Orofac Pain2009;23:303-11.
- 20. Hirata FH, Guimarães AS, Oliveira JX, Moreira CR, Ferreira ET, Cavalcanti MG. Evaluation of TMJ articular eminence morphology and disc patterns in patients with disc displacement in MRI. Braz Oral Res 2007;21:265-71.
- 21. Campos MI, Campos PS, Cangussu MC, Guimarães RC, Line SR. Analysis of magnetic resonance imaging characteristics and pain in temporomandibular joints with and without degenerative changes of the condyle. Int J Oral Maxillofac Surg 2008;37:529-34.

Corresponding Author:

Elahe Mahmoudi Hashemi Bojnurd Dental School Shahriar Avenue, Bojnurd, Iran Tel: +989155055834 E-mail: elahe_m_h@yahoo.com